

Best



Worst

Dr. J Ross

Clinical Cases: “Best Case Ever” or “I Would Never Do That Again!”

John Ross, MD
Regional Medical Center

Learning Objective

Upon completion of this activity, participants will be able to:

- Discuss clinical cases that resulted in negative and positive outcomes

6 ARM GRAFTS

CLASS 4 ACCESS CHALLENGED

CREATE NEW ACCESS

3 EXPLORATIONS



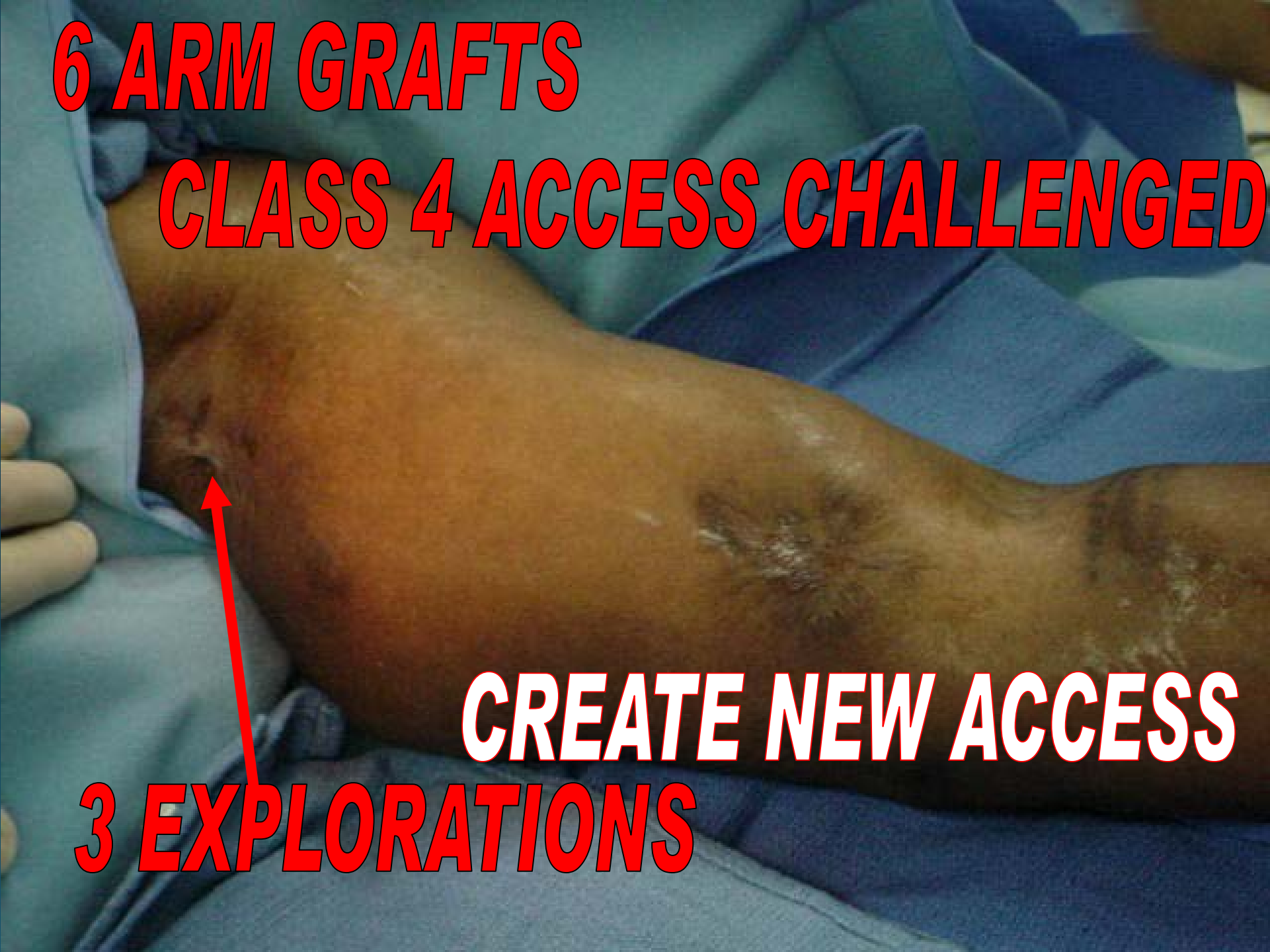

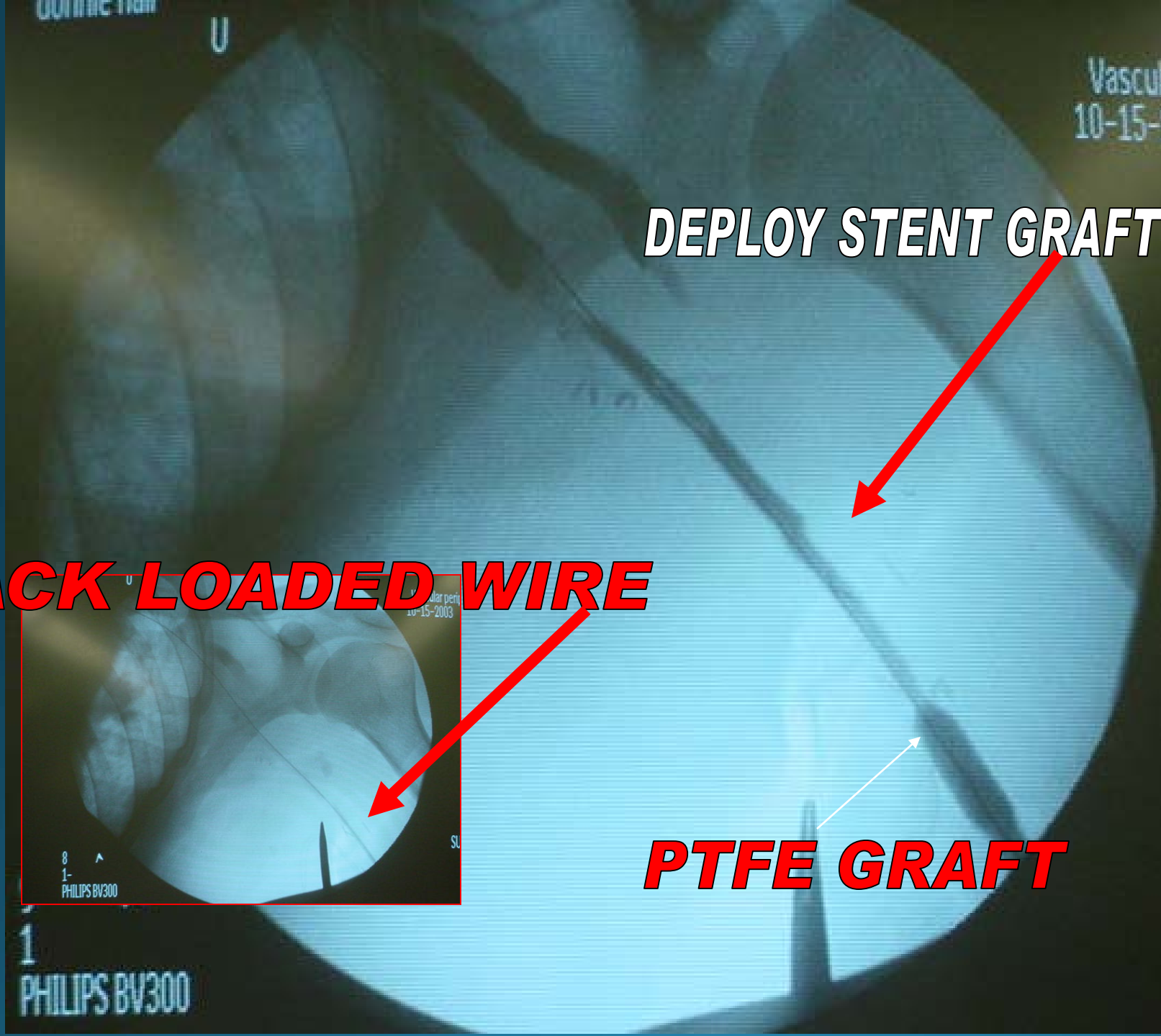

DEPLOY STENT GRAFT

BACK LOADED WIRE

PTFE GRAFT

NO SUTURES

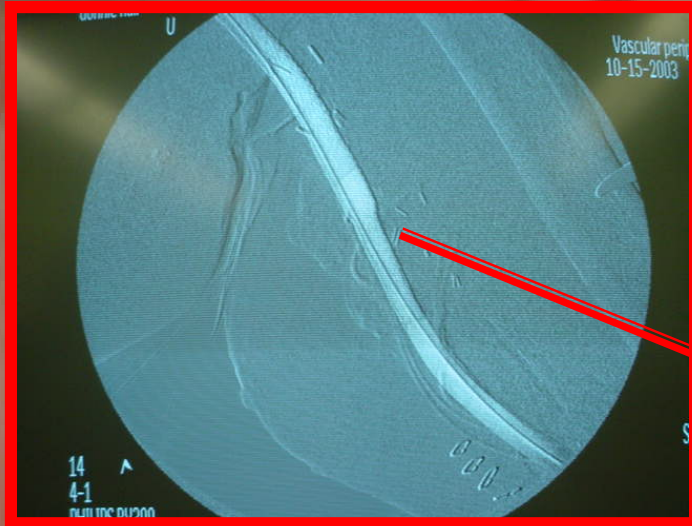

GRAFTSTENTAMOSIS

GRAFTSTENTAMOSIS



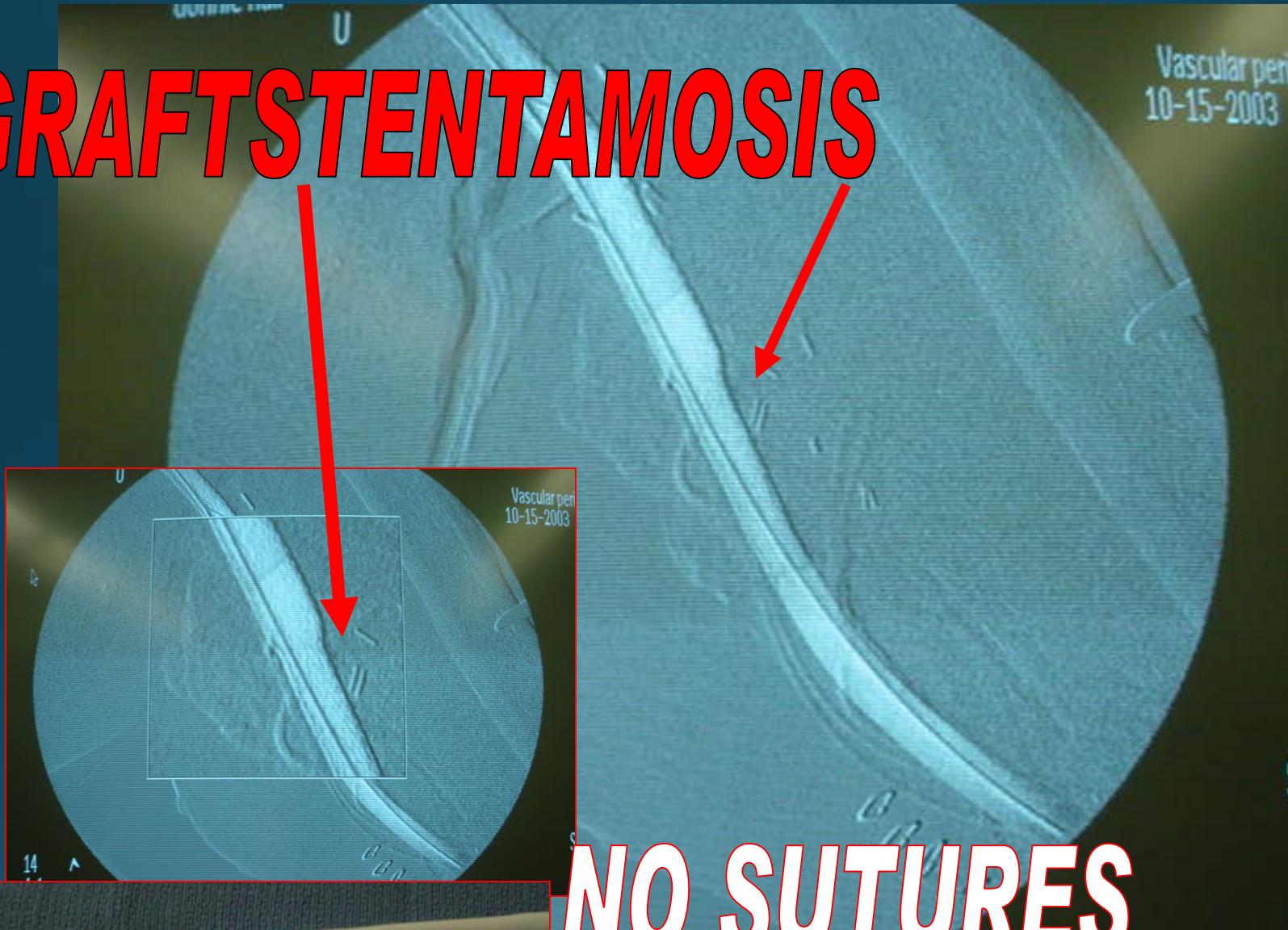

NO SUTURES





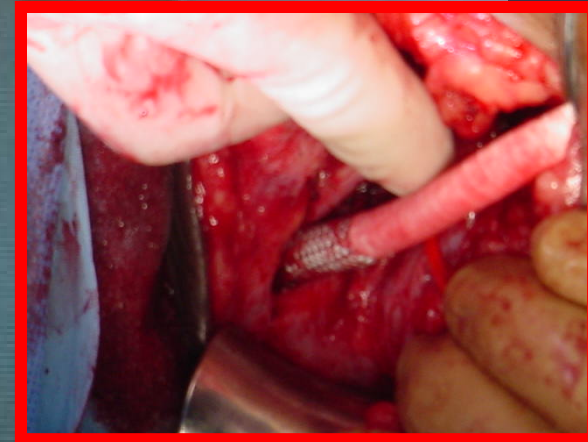

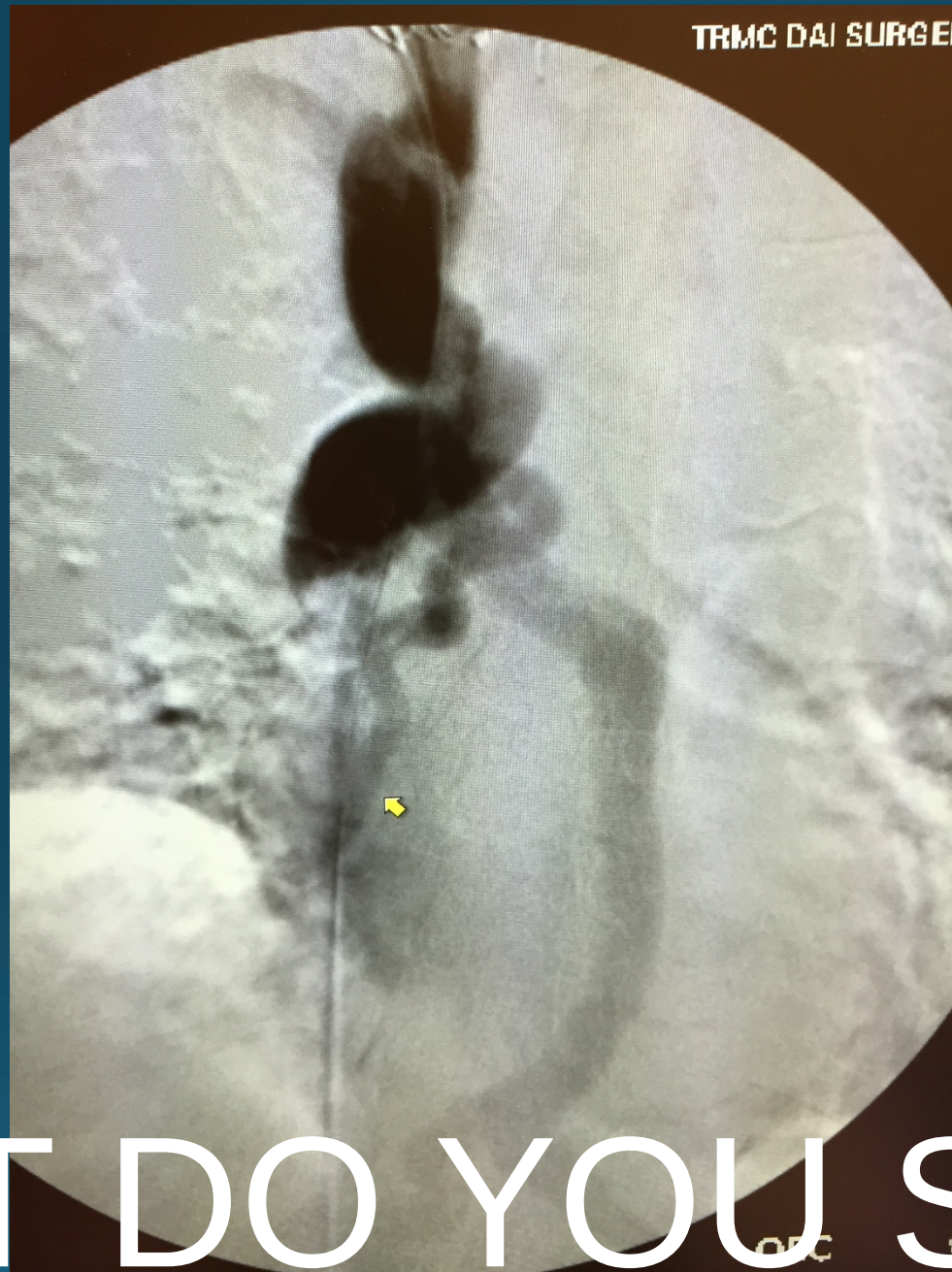

WHAT DO YOU SEE??

SVC EXPLOSION

1. WHAT DO YOU SEE?
2. WHAT DO YOU DO?
3. WHAT DO YOU NEED?
4. HOW DO YOU FEEL?



OEC



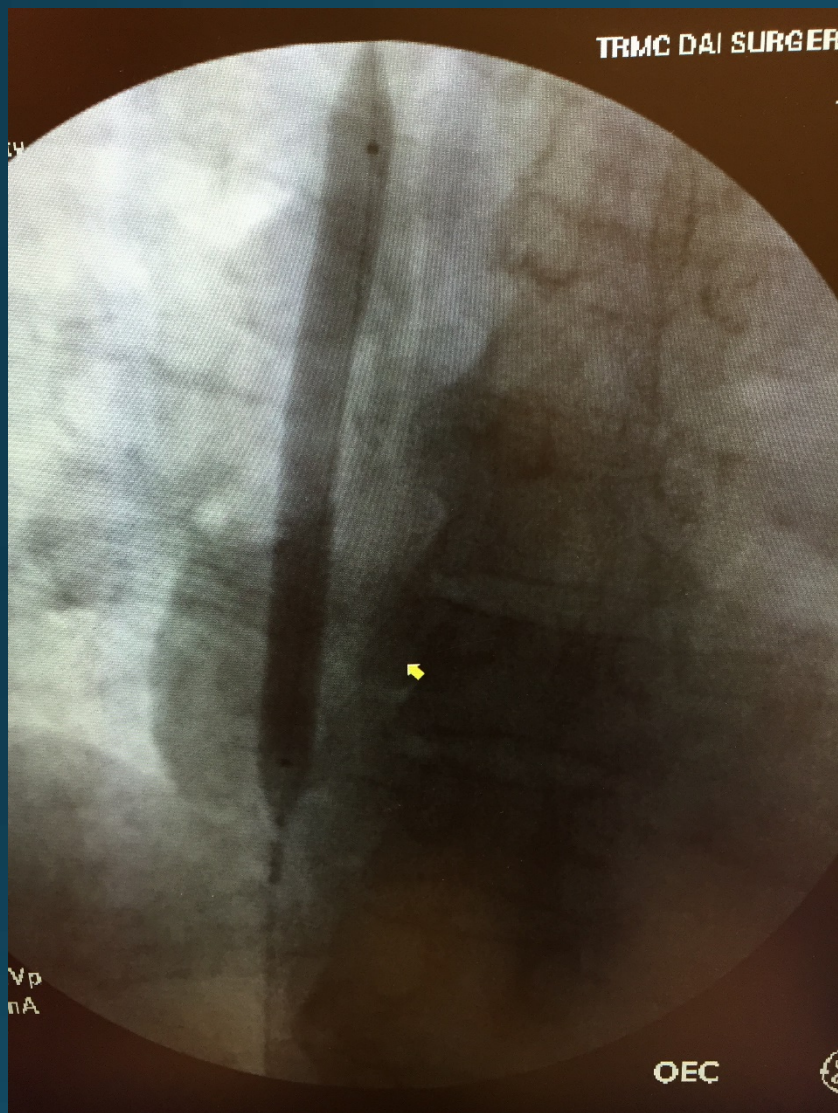

8x8 balloon



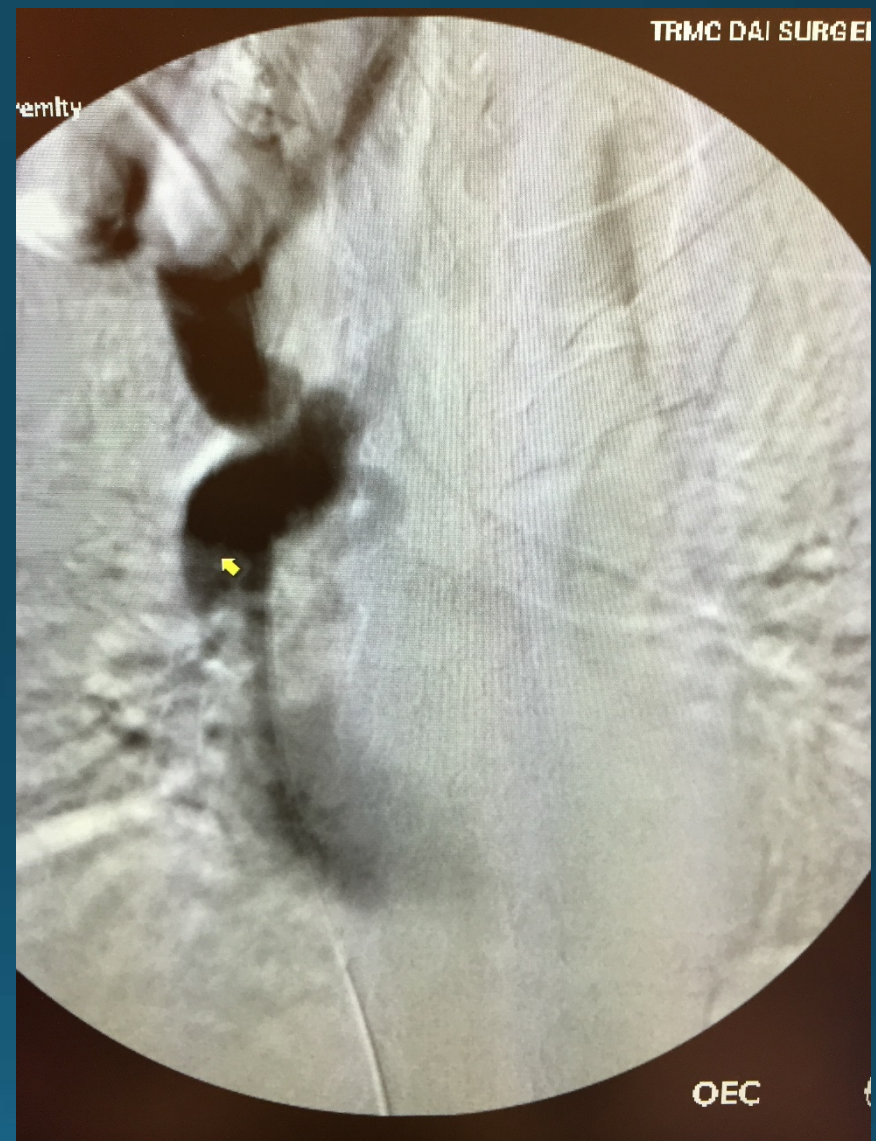

After

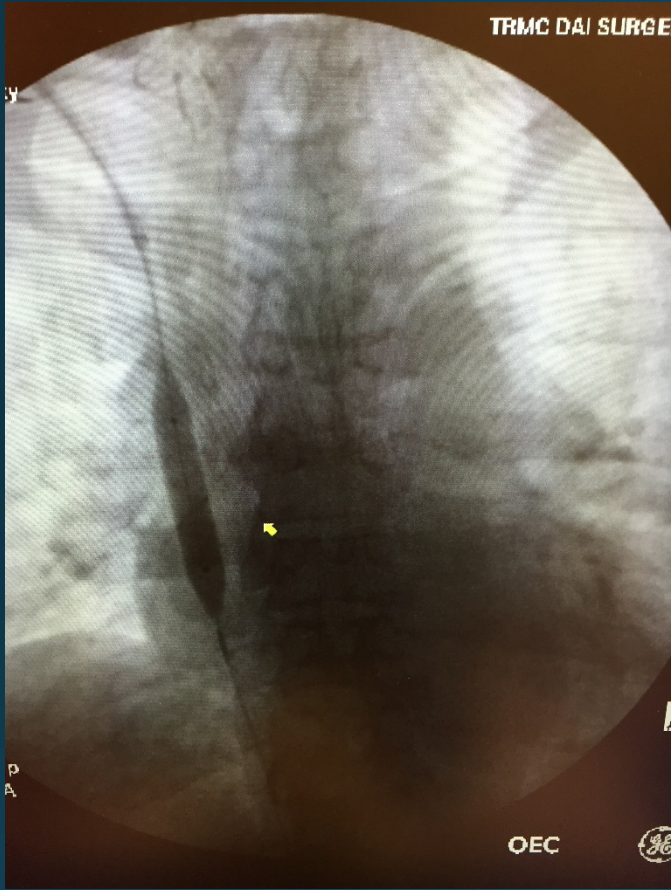

10x4 balloon

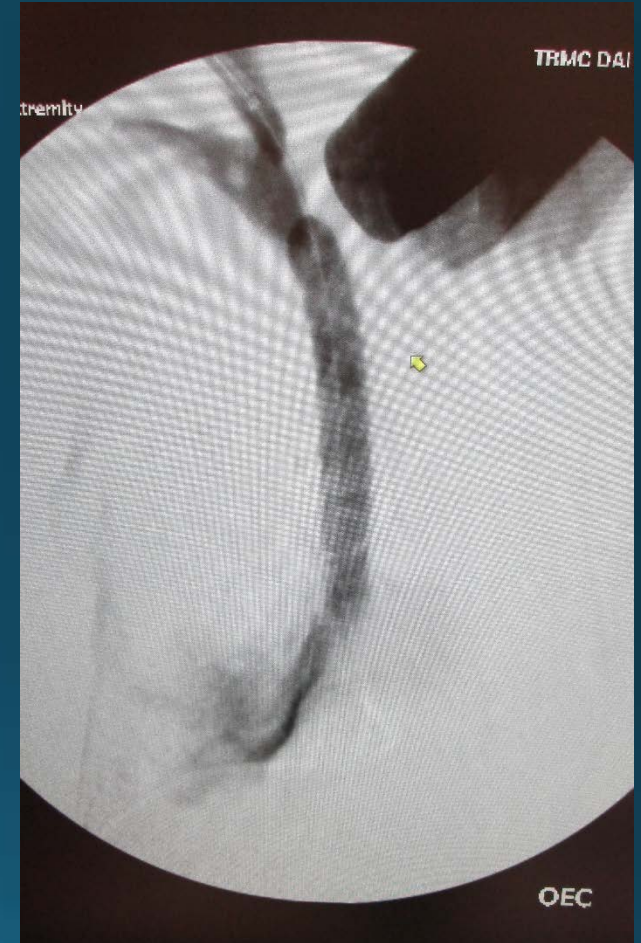

13x10 Stent

BALLOON RUPTURE OF SVC INTO CHEST!



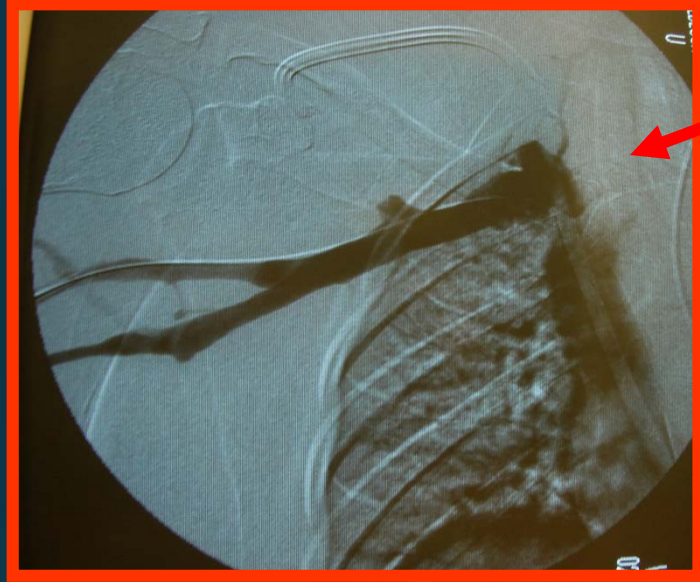

ZONE 2!



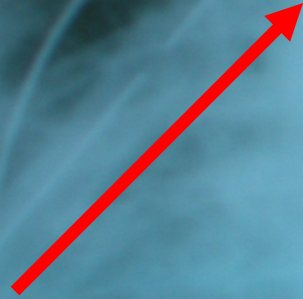

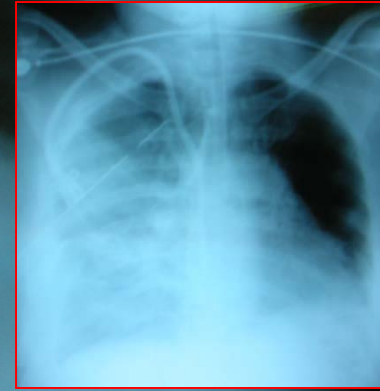

RUPTURED SVC!
10mm PTA

BP 70/30 **HEART RATE 160**